Case courtesy of Ellen Connor, MD PhD and
Daniel Kirsch



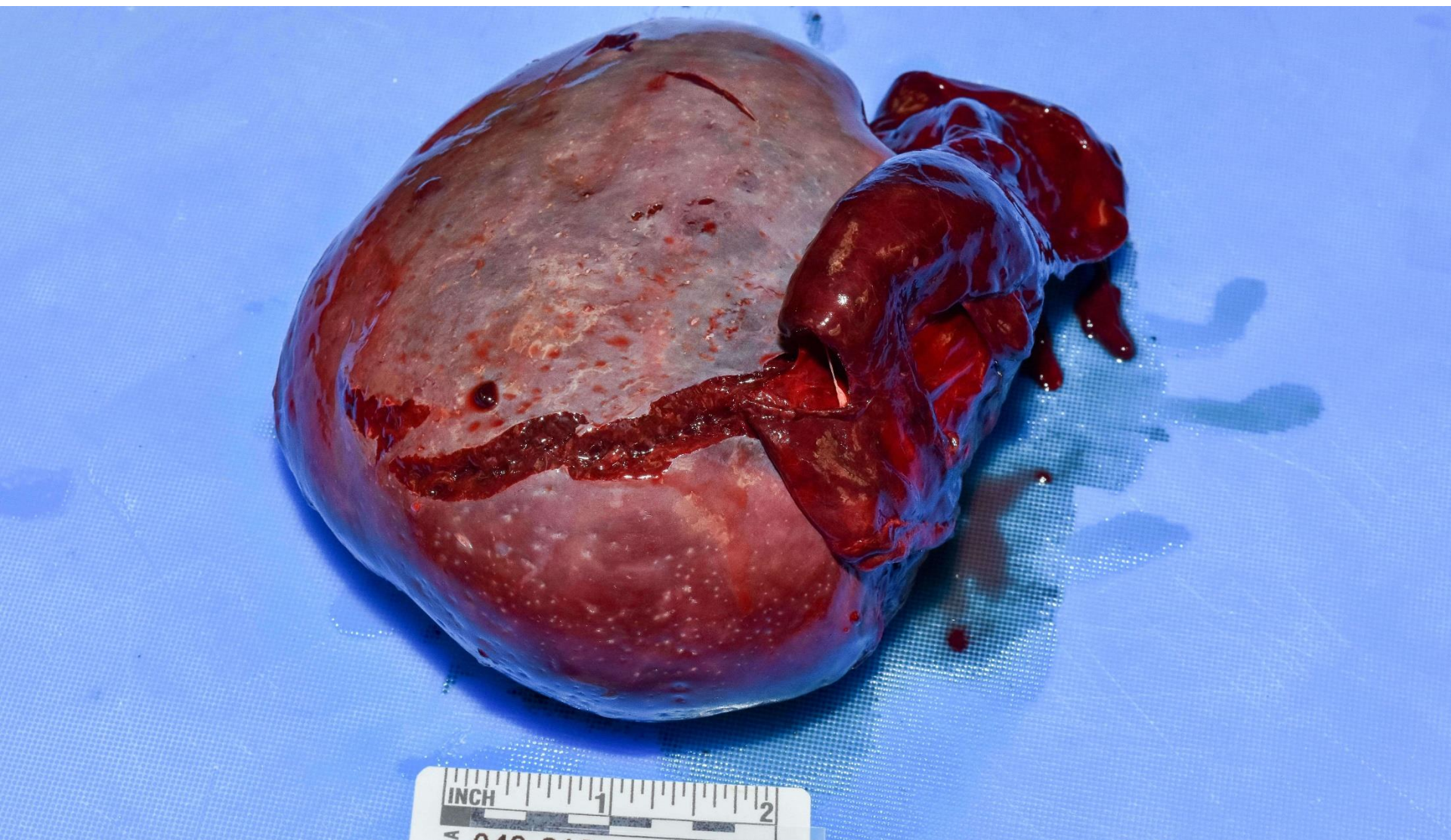

Case courtesy of Ellen Connor, MD PhD and
Daniel Kirsch



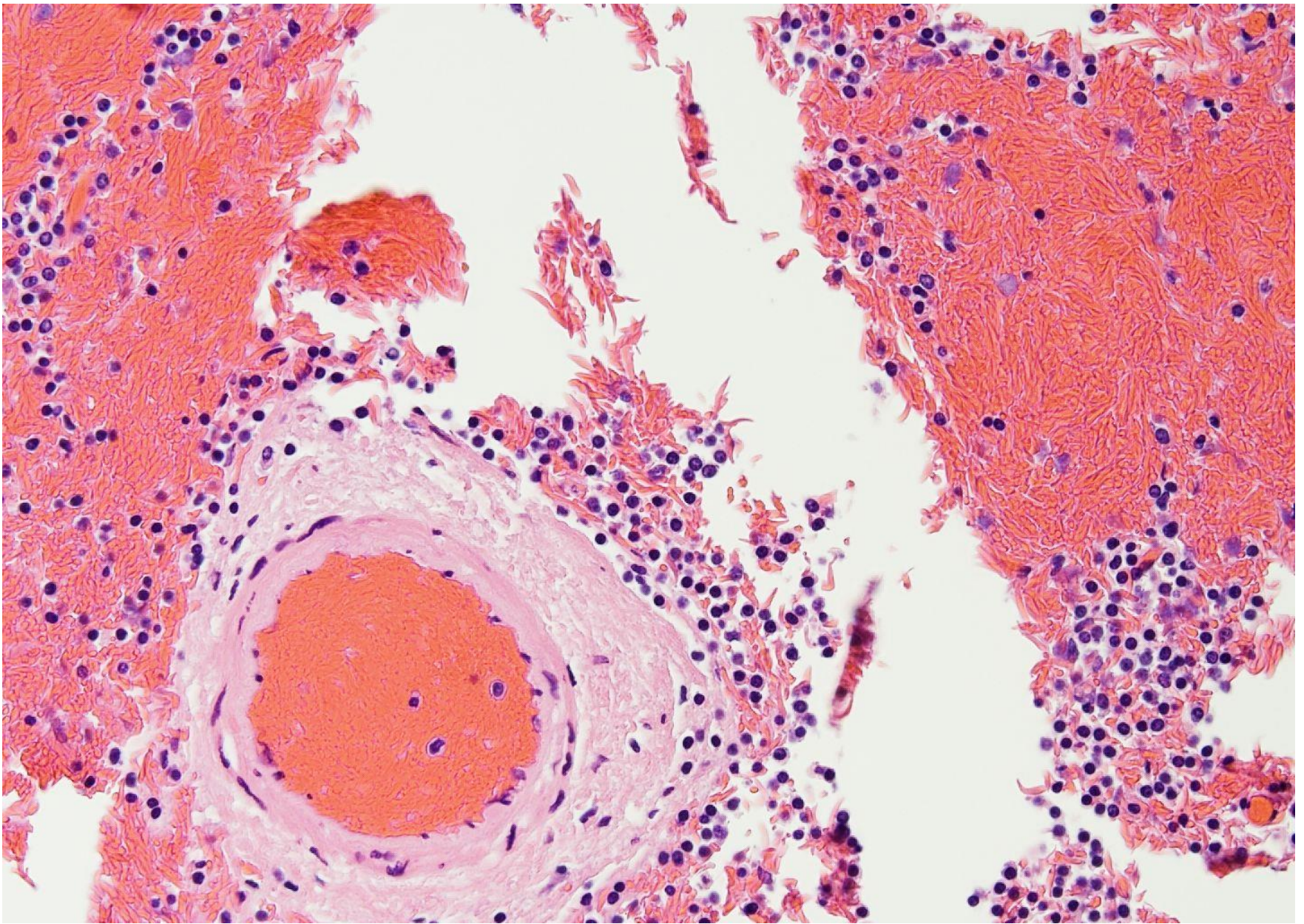

Case courtesy of Ellen Connor, MD PhD and
Daniel Kirsch

1. A 48-year-old Black woman was found unresponsive at home and was declared dead at the scene. Past medical history includes recurrent UTI's, hypertension, and remote COVID-19 infection. Autopsy findings are pictured above. What underlying condition or process is most likely involved?

- ☐ COVID-19 infection
- ☐ Hurler syndrome
- ☐ Hepatic schistosomiasis
- ☐ Sickle cell disease
- ☐ Chronic myelogenous leukemia

A. COVID-19 infection (7.33% responses)

COVID-19 infection, especially in someone with SCD, has been reported to acutely cause RBC sickling and splenic sequestration, resulting in patients presenting with severe anemia^{1 2}. Pulmonary complications, including ARDS, are exacerbated in COVID-19 patients with SCD³. A case series of SCD patients with COVID-19 infection reported multiple manifestations of vaso-occlusive crises, but did not report splenomegaly or rupture⁴. In a subset of patients, COVID-19 infection may trigger secondary hemophagocytic lymphohistiocytosis (HLH), which may present with splenomegaly⁵. However, this is an acute complication that occurs in the context of multi-organ failure and not from a remote and resolved infection.

B. Hurler syndrome (HS) (3.04% responses)

HS is an inborn error of metabolism caused by a deficiency of the alpha-L-iduronidase (IDUA) enzyme resulting in accumulation of glycosaminoglycans in liposomes. Splenomegaly is a common feature of HS, along with multi-organ morbidity⁶. However, without treatment HS is fatal, with a median survival age of 8.7 years⁷. This makes it highly unlikely in this adult patient.

C. Hepatic schistosomiasis (13.55% responses)

Schistosomiasis is a tropical disease that is endemic to Africa, Asia, and South America, caused by skin contact with *Schistosoma* larvae in fresh water⁸. Splenomegaly in the context of *Schistosoma* infection is explained by schistosoma eggs causing chronic liver inflammation leading to hepatic fibrosis and splenomegaly^{9 10}. This has been reported in about 5-7% of patients¹⁰. In our case, there were no pathologic findings in the liver, and sickled cells are identified in the spleen histology.

D. Sickle cell disease (SCD) (Correct answer, 65.28% responses)

SCD is caused by a mutation of the beta-globin gene for hemoglobin (HbG). SCD prevalence is higher in Black patients in the United States when compared to other racial groups^{11 12}. Deoxygenation allows for the irreversible polymerization of HbG, leading to sickle-shaped erythrocytes that are stiff, non-compliant, and cause vaso-occlusive crises¹³. There are a spectrum of splenic findings in SCD patients, including functional hyposplenism and splenic atrophy¹⁴. In these cases, autosplenectomy is due to repetitive vaso-occlusive events from sickled erythrocytes^{15 16 17}. The attached additional photos show an autoinfarcted spleen from a 40-year-old SCD patient compared to a normal adult spleen (A) and a 4 month old infant spleen (B) (photos courtesy of Reade Quinton MD). However, erythrocytic sickling can also lead to splenic sequestration, splenomegaly, and subsequent splenic crisis and anemia, which is most often seen in pediatric patients but can occur at any age¹⁸. Spontaneous splenic rupture can occur due to massive erythrocyte sequestration during a sickle crisis and should be treated surgically by splenectomy¹⁹. In this case, massive amounts of sickled erythrocytes are clearly seen histologically in the spleen, making SCD the most likely underlying condition for atraumatic splenic rupture.

E. Chronic myelogenous leukemia (CML) (10.79% responses)

Splenomegaly is commonly seen in myeloproliferative disorders such as CML and has rarely been reported to cause splenic rupture^{20 21}. This is due to infiltration of the spleen by malignant cells and can occur in other hematological malignancies²². In splenomegaly due to CML, a pronounced granulocytic infiltrate is seen histologically in the spleen, which is not present in the decedent. Of note, if leukemia is included in the differential diagnosis, one should consider submitting a section of bone marrow for histologic evaluation.



A. Normal adult spleen compared to adult auto infarcted spleen.



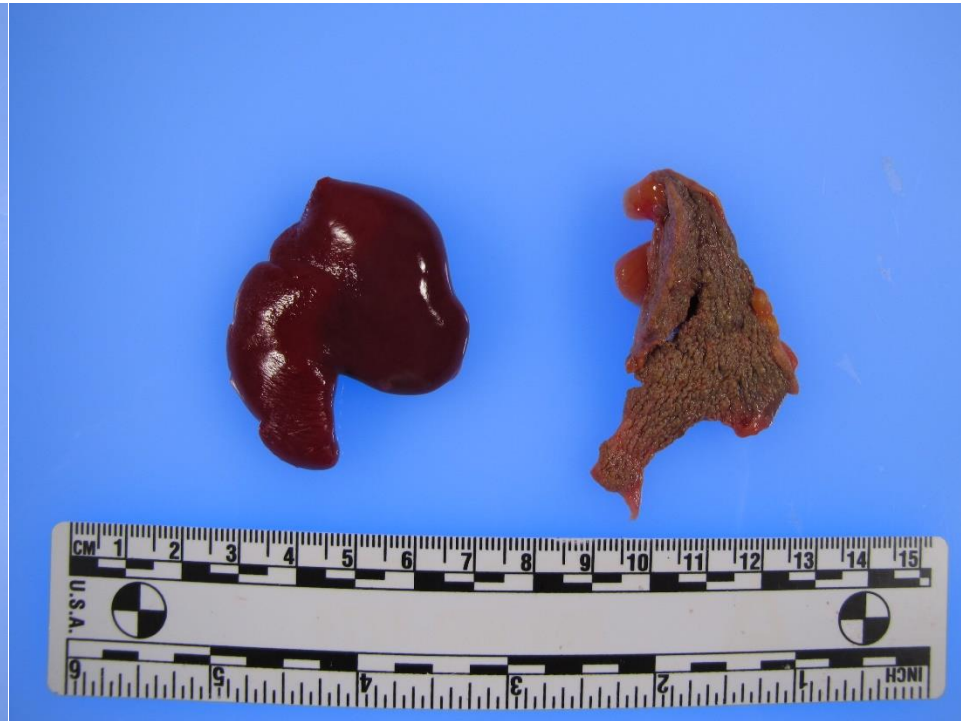

B. Normal 4-month-old spleen compared to adult auto infarcted spleen.

1. Hussain, F. A. *et al.* COVID-19 infection in patients with sickle cell disease. *Br. J. Haematol.* **189**, 851–852 (2020).
2. Jacob, S., Dworkin, A. & Romanos-Sirakis, E. A pediatric patient with sickle cell disease presenting with severe anemia and splenic sequestration in the setting of COVID-19. *Pediatr. Blood Cancer* (2020).
3. John, N. A. & John, J. E. Implications of COVID-19 infections in sickle cell disease. *Pan Afr. Med. J.* **36**, (2020).
4. McCloskey, K. A., Meenan, J., Hall, R. & Tsitsikas, D. A. COVID-19 infection and sickle cell disease: a UK centre experience. *Br. J. Haematol.* **190**, e57–e58 (2020).
5. Mehta, P. *et al.* COVID-19: consider cytokine storm syndromes and immunosuppression. *The Lancet* **395**, 1033–1034 (2020).
6. Aldenhoven, M., Boelens, J. & de Koning, T. J. The Clinical Outcome of Hurler Syndrome after Stem Cell Transplantation. *Biol. Blood Marrow Transplant.* **14**, 485–498 (2008).
7. Moore, D., Connock, M. J., Wraith, E. & Lavery, C. The prevalence of and survival in Mucopolysaccharidosis I: Hurler, Hurler-Scheie and Scheie syndromes in the UK. *Orphanet J. Rare Dis.* **3**, 24 (2008).
8. Gryseels, B., Polman, K., Clerinx, J. & Kestens, L. Human schistosomiasis. *The Lancet* **368**, 1106–1118 (2006).
9. Romano, A. *et al.* FOXP3+ Regulatory T Cells in Hepatic Fibrosis and Splenomegaly Caused by *Schistosoma japonicum*: The Spleen May Be a Major Source of Tregs in Subjects with Splenomegaly. *PLoS Negl. Trop. Dis.* **10**, e0004306 (2016).
10. Kloetzel, K. Splenomegaly in schistosomiasis *mansoni*. *Am. J. Trop. Med. Hyg.* **11**, 472–476 (1962).
11. Brousseau, D. C., Panepinto, J. A., Nimmer, M. & Hoffmann, R. G. The number of people with sickle-cell disease in the United States: national and state estimates. *Am J Hematol* **85**, 77–78 (2010).
12. Hassell, K. L. Population estimates of sickle cell disease in the US. *Am. J. Prev. Med.* **38**, S512–S521 (2010).
13. McCavit, T. L. Sickle cell disease. *Pediatr. Rev.* **33**, 195–206 (2012).
14. Khatib, R., Rabah, R. & Sarnaik, S. A. The spleen in the sickling disorders: an update. *Pediatr. Radiol.* **39**, 17–22 (2009).
15. Ah, A.-S. *et al.* Splenic complications of the sickling syndromes and the role of splenectomy. *J. Pediatr. Hematol. Oncol.* **21**, 401–406 (1999).
16. Lammers, A. J. J. *et al.* Hyposplenism: Comparison of different methods for determining splenic function. *Am. J. Hematol.* **87**, 484–489 (2012).
17. Di Sabatino, A., Carsetti, R. & Corazza, G. R. Post-splenectomy and hyposplenic states. *The Lancet* **378**, 86–97 (2011).
18. Kane, I. & Nagalli, S. Splenic Sequestration Crisis. in *StatPearls* (StatPearls Publishing, 2020).
19. Renzulli, P., Hostettler, A., Schoepfer, A. M., Gloor, B. & Candinas, D. Systematic review of atraumatic splenic rupture. *Br. J. Surg.* **96**, 1114–1121 (2009).
20. Pozo, A. L., Godfrey, E. M. & Bowles, K. M. Splenomegaly: Investigation, diagnosis and management. *Blood Rev.* **23**, 105–111 (2009).
21. Jafferbhoy, S., Chantry, A., Atkey, N., Turner, D. & Wyld, L. Spontaneous splenic rupture: an unusual presentation of CML. *Case Rep.* **2011**, bcr0220113879 (2011).
22. McKenzie, C. V., Colonne, C. K., Yeo, J. H. & Fraser, S. T. Splenomegaly: Pathophysiological bases and therapeutic options. *Int. J. Biochem. Cell Biol.* **94**, 40–43 (2018).