#### Interface Astroglial Scarring, a Pattern of Brain Damage in Blast-Exposed Service Members with Prominent Persistent Behavioral/Neurologic Symptomatology, Including Suicide

Daniel P. Perl, MD<sup>1,3</sup>, Diego Iacono, MD, PhD<sup>2,3,4</sup>, C. Harker Rhodes, MD, PhD<sup>3,4</sup> <sup>1</sup>Department of Pathology and <sup>2</sup>Neurology, Uniformed Services University, F. Edward Hébert School of Medicine, Bethesda, MD

<sup>3</sup>Center For Neurosciences and Regenerative Medicine, Brain Tissue Repository and Neuropathology Core <sup>4</sup>Henry M. Jackson Foundation for the Advancement of Military Medicine, Rockville, MD



## **Required Disclaimer**

The opinions expressed herein are those of the presenter(s) and are not necessarily representative of those of the government of the United States, the Uniformed Services University of the Health Sciences (USUHS), the Department of Defense (DoD); or, the United States Army, Navy or Air Force.







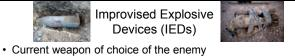

- Inexpensive, unsophisticated technology, requires little training to build
- Effective, especially with remote detonation
- Responsible for at least 60% of battlefield casualties





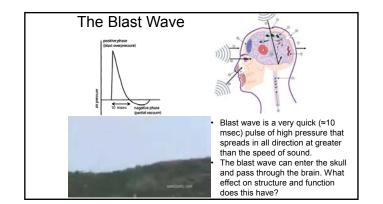

## Common <u>Persistent</u> Symptoms In Post-Blast TBI Subjects

- **Physical:** headache, nausea, vomiting, dizziness, fatigue, blurred vision, sleep disturbance, sensitivity to light/noise, balance problems, hearing difficulties/loss
- **Cognitive:** impaired attention, concentration, recent memory, speed of processing, judgment, executive function
- Behavioral/emotional: depression, anxiety, agitation, irritability, impulsivity, aggression, substance abuse, suicide

## Can Neuroimaging Studies of Post-Blast TBI Patients Provide Answers?

To date, <u>no</u> routine neuroinaging studies have provided a consistent signal alteration to indicate the presence of pathological lesions in the brains of post-blast TBI patients with significant persistent symptomatology.

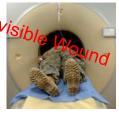

# Acute Effects after Blast Exposure

What do we know about the <u>acute</u> (immediate) effects on the human brain after exposure to an high explosive, like an IED?

> One would think that this question has been extensively researched and that we can answer it in detail.

## Trinitrotoluene (TNT) The Prototype High Explosive

- · First synthesized in 1863 as a yellow dye
- Its properties as an extremely potent explosive were not recognized until many years later.
- In 1902, TNT was first added to the core of artillery shells, producing projectiles that could deliver a powerful explosive force on impact.
- The widespread use of such explosive artillery shells was introduced in World War I.



## World War I (The Great War) 1914-1918

The war quickly evolved into trench warfare, especially on the Western Front with the battles of Ypres, Somme and Verdun. These battles involved lengthy exchanges of artillery shells.



### The Battle of Verdun (Feb. 21-Dec. 18, 1916)

- A prolonged artillery battle in which a total of 40,000,000 artillery shells were exchanged!
- Total Allied and German casualties were estimated at 500,000+ (306,000 deaths).
- 70% of the casualties was caused by artillery fire.
- Many deaths occurred in the vicinity of the artillery blast, yet with no overt signs of injury to the head.





Long-term Effects after Blast Exposure

What do we know about the <u>long-</u> <u>term</u> effects on the human brain after exposure to an high explosive?



developed a spectrum of behavioral symptoms which precluded continuation to serve on the battlefield. Most of these patients were categorized as either having NYDN (Not Yet Diagnosed, Neurologic), neurasthenia or simply "shell shock."

# Shell Shock

- No accepted clinical definition
- In one study, 60% had been "concussed."
- Clinical symptoms included:
  - -Persistent headaches
  - Poor concentration
  - -Amnesia
  - -Difficulty sleeping
  - -Abrupt mood swings
  - Impulsive acts, including suicide





#### Recent Literature on the <u>Long-Term Effects</u> of Blast TBI on the Human Brain: Does it Lead to CTE?

- Omalu, et al. 2011 1 case of CTE following deployment to Iraq with blast TBI (plus multiple impact TBIs)
- Goldstein, et al. 2012; McKee, Robinson 2014 4 or 5 cases of CTE in veterans with blast TBI
- Ryu, et al. 2014; 6 cases with blast TBI -Evidence of injury to axons
  - -No tau pathology (that is, no CTE seen)





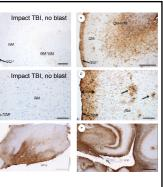

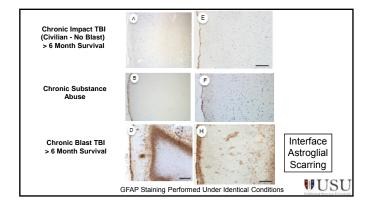

- Navy Seal deployed multiple times to Iraq, Lebanon, Afghanistan
- Numerous blast exposures with multiple episodes of ruptured tympanic membranes. Participated in missions in which team members died of acute blast exposure
- Severe, intractable sleep disturbance
  Hearing loss, headache, depression, anxiety, PTSD (nightmares, hypervigilance, agitation, avoidance).
- vigilance, agitation, avoidance).Severe alcohol abuse
- Died of suicide (hanging) at age 29



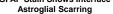

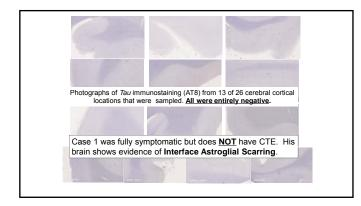

- Navy Seal
- Multiple deployments
- Alcohol abuse
- Severe sleep disturbance, headaches, memory problems
- Diagnosed with PTSD
- Wife obtained court order of protection and sought involuntary psychiatric evaluation
- Died of drowning (likely suicidal) at age 35

V 📚 🧐 🖉

GFAP staining of Case 2 reveals evidence of interface astroglial scarring.

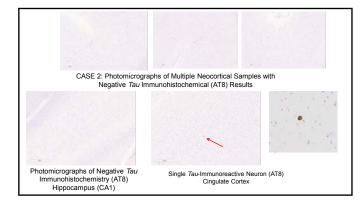

Case 3 • US Army medic	
<ul> <li>In very close proximity to IED</li> </ul>	Neuropathology Results:
<ul> <li>Alcohol abuse</li> </ul>	Interface Astroglial Scarring
<ul> <li>Depression, headaches, sleep disorder, impulsiveness, outbursts of anger, PTSD</li> </ul>	Negative tau staining
• Died – gunshot wound to head at age 36	



- Former Navy Seal who served in Desert Storm, OIF and OEF where he was considered to be highly competent, reliable and emotionally stable.
- In combat and training exercises, exposed to numerous blasts at close proximity.
- Wrestled in high school (no football), 3 MVAs
  Developed persistent headaches, sleep
- disturbance, short-term memory problems, jumbled speech, trouble maintaining mental focus.
- Following discharge from service, clinicians described poor eye contact, flat affect and low voice tone and diagnosed PTSD.
  He died of a self-inflicted gunshot wound (age
- 45).

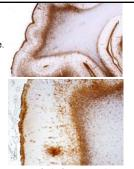

GFAP Stain Shows Interface Astroglial Scarring

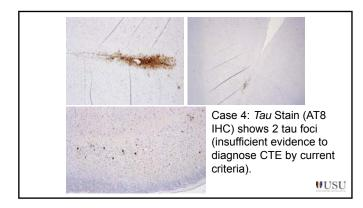

#### Case 5

- Navy Seal, numerous blast exposures in training and missions.
- Drinking excessively, headaches, sleep disorder, erratic behavior, lack of organization, anxiety, depression, diagnosed with PTSD.
- NICOE workup revealed 10 deployments, exposure to over 300 breeches, 100 mortar launches, 6-7 incoming rocket propelled grenade blasts and 20-30 other nearby grenade blasts.
- Death from self-inflicted gunshot wound (age 46)

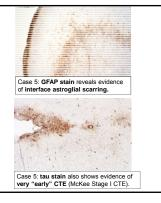

- Age 18: assaulted, hit on head with iron mallet with LOC
- Played football in high school, college and arena (post-college), several concussions, no LOC
- Navy Seal, numerous blast exposures in training and missions.
- Drinking excessively, headaches, sleep disorder, erratic behavior, lack of organization, anxiety, depression, diagnosed with PTSD.
- NICOE workup revealed 10 deployments, exposure to over 300 breeches, 100 mortar launches, 6-7 incoming rocket propelled grenade blasts and 20-30 other nearby grenade blasts.
- Death from self-inflicted gunshot wound (age 46)

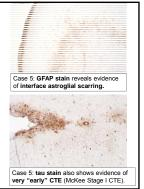

### Neuropathologic Evaluation Of 5 Cases of Service Members With Blast TBI Who Died of Suicide

Case	Age at Death	Mil. Service	PTSD	Other TBI exposure	NP Diagnosis
Case 1	29 years	Navy Seal	Yes	Wrestling	IAS, no tau (no CTE)
Case 2	35 years	Navy Seal	Yes	None known	IAS, no tau (no CTE)
Case 3	36 years	Army Medic	Yes	None known	IAS, no tau (no CTE)
Case 4	45 years	Navy Seal	Yes	Wrestling, MVA	IAS, 2 foci of tau (not sufficient for CTE diagnosis)*
Case 5	46 years	Navy Seal	Yes	Football, TBI	IAS, early (Stage I) CTE*

\* The extent of tau pathology identified in cases 4 and 5 was not considered sufficient to significantly contribute to the symptoms noted clinically.

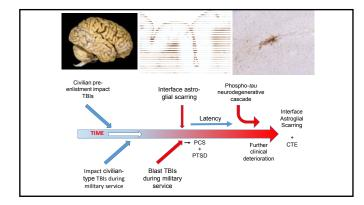



#### This is a 'Game Changer'... (def. – an event, idea or procedure that effects a significant shift in the current manner of doing or thinking about something)

current manner of doing or thinking about something)
• Currently, <u>Interface Astroglial Scarring</u> can only be diagnosed at

- currentiy, <u>interface Astrogilal Scarring</u> can only be diagnosed at autopsy
- Need to find a means to diagnose it in living individuals (Neuroimaging or other biomarkers?)
- How common is it among active duty and retired Service Members? SOF combatants?
- Interface Astroglial Scarring could affect a large percentage of postdeployed Service Members who have persistent symptoms following significant blast exposure.

USU

- What dose of blast exposure is required to produce Interface Astroglial Scarring? Do multiple smaller doses = a single larger dose?
- What role does Interface Astroglial Scarring play in the high risk of blast-exposed Service Members to develop PTSD, suicide and other behavioral issues?
- Develop an animal model to investigate its biology (real progress being made)
- Devise new targeted prevention (helmet/armor design) and treatment strategies

USU

#### Structural Brain Damage vs "Mental Health" Problem

- Many of the issues blast-exposed Service members are currently struggling with may <u>not</u> strictly be related to "mental health" problems.
- Symptomatic blast-exposed Service Members diagnosed with PTSD may have distinctive microscopic brain abnormalities (lesions) that cannot be detected by current brain imaging studies.
- The presence of these brain abnormalities could contribute to both the neurologic and behavioral symptoms exhibited by these patients.
- Approaches to diagnosis and treatment of affected individuals need to now consider the potential presence and significance of these brain lesions.



_		

The War to End All Wars, sadly, did not accomplish the goal of ending war. We continue to struggle with the long-term effects of military TBI. This problem will undoubtedly be encountered in the future. Hopefully, our ongoing studies will provide new avenues towards dealing with these difficult and lasting consequences of participation in warfare. participation in warfare.



1916

# Blast TBI – No Longer a Strictly Military Issue

With episodes, such as the bombing of the Alfred P. Murrah Building (Oklahoma City), Boston marathon, and the recent Paris and Brussels attacks, the long-term effects of blast TBI are no longer strictly a military issue. Increasing numbers of available to the support to the support of the s civilians are also being exposed to these weapons.





		_
		_
		_
		_

We need to pause to thank the Service Members and their families who have agreed to brain donation.

Without this precious gift, we could not do our work. Many of our donor families have expressed the feeling that although their loved ones have made the ultimate sacrifice, through brain donation, they continue to serve their Country.





Funding Support from the Defense Health Program of the US Department of Defense www.researchbraininjury.org